

Erythrodermiaichthyosisformis congenital – A case report

Vesna Ambarkova¹, Elizabeta Zisovska², Goce Kalcev³, Josif Misevski⁴, Katerina Damevska⁵, Bashkim Ismaili⁶, Jovan Ambarkov⁷

From, ¹Faculty of Dental Medicine, ⁵Chief of Pediatric Dermatology, University Clinic of Dermatology, Faculty of Medicine, ⁷Student at Faculty of medicine, University St. Cyril and Methodius, Skopje, Republic of North Macedonia, ²University Clinic for Gynecology and Obstetrics, Skopje, N. Macedonia, ³Faculty of Medical Sciences, University GoceDelcev-Shtip, ⁴Ministry of Health, Skopje, N. Macedonia, ⁶Policlinic Dr Bashkim, Gostivar, Republic of North Macedonia

Correspondence to: Dr.VesnaAmbarkova, Faculty of Dental Medicine, University of St.Cyril and Methodius, Skopje 1000, Republic of North Macedonia. Email ID: ambveki@yahoo.com

Received - 27 July 2019

Initial Review – 21 August 2019

Accepted – 10 September 2019

ABSTRACT

Non-bullous congenital ichthyosi-form erythroderma is an autosomal recessive congenital keratinization disorder. We present the only one registered case of congenital non-bullous ichthyosiformerythroderma in North Macedonia. Our patient now is a 29-year old man from Gostivar. He was born with low birth weight and a low Apgar score (5/7). After birth, the skin was so cracked, that there were bleeding in certain places. Furthermore, the entire body, especially the head, was covered with yellow-green scales of varying size, which were firmly attached to the substrate. There was no history of similar or same illness in the family. Little is known about the oral manifestations of this disorder. The prognosis is variable. The disease has a strong impact on the quality of life due to altered physical appearance, problematic symptoms and treatment restrictions.

Key words: Congenital, Recessive, Non-bullous congenital ichthyosiformerythroderma, oral manifestations

An ichthyosis is a heterogeneous group of hereditary and acquired forms of diseases. The name derives from the Greek word “ichthys” meaning fish and is a descriptive name for the group of genodermatoses with impaired keratinization, followed by dry skin and appearance of peels/squids of varying size, shape, and color. It usually manifests itself from birth and lasts until the end of life, so that it does not affect life expectancy, except in extremely severe forms. Nonsyndromic ichthyoses, also known as autosomal recessive congenital ichthyosis (ARCI), this group consists of arlequinichthyosis, lamellar ichthyosis (LI), and congenital ichthyosiformerythroderma [1]. In the group of keratinopathic ichthyosis, which are caused by keratin mutations, epidermolytic ichthyosis (EI) and superficial epidermolytic ichthyosis are included. Ichthyosis covers

more than 20 diseases, which are classified in the following basic clinical forms [2,3]:

- Ichthyosis vulgaris/ Ichthyosis simplex/ Ichthyosis vulgaris dominans
- Ichthyosis X-Conjuncta/ Ichthyosis vulgaris recessive/ X-linked recessive ichthyosis
- Ichthyosis Lamellaris erythrodermia Ichthyosis formis congenital non bullosa
- Ichthyosis Epidermolytica/ erythrodermia Ichthyosis formis congenital bullosa/ Hyperkeratosis epidermolytica/ Ichthyosis bullosa
- Harlequin Foetus/ Ichthyosis congenital letalis

Erythrodermiaichthyosisformis congenital is an autosomal recessive genetic heterogeneous disease that occurs due to

certain gene mutations. The incidence of moderate to severe Erythrodermiaichthyosisformis congenital varies between 200-400 cases every year. These premature newborns are often covered with a membrane that is friable. After the disappearance of the cellophane lining appears a picture of ichthyosiformerythroderma, with hulls on the body and face, and larger limbs of the limbs. There is an ectropion that can persist throughout life, as well as hyperkeratosis of the palms and feet to varying degrees. Corneal white plaques on the skin cause flexor contractures of the limbs. Fingers are underdeveloped, intolerance to heat, alopecia, nail dystrophy, hearing. Erythema migrans over time may be less pronounced, but desquamation persists.

Nonbullous congenital ichthyosiformerythroderma (NBCIE) is an autosomal recessive form of inherited ichthyosis. The incidence of this disorder is about 1 in 300,000 births. Clinically, NBCIE appears as generalized erythroderma with fine white scales that gradually replace the collodion membrane. Other associations include ectropion, eclabium especially in babies born with Harlequin type ichthyosis scalp alopecia, decreased sweating with heat intolerance, and nail dystrophy [4, 5, 6]. Symptoms are different in each patient, so that two patients with the same type of Ichthyosis have different symptoms. We present the only one registered case of congenital non-bullous ichthyosiformerythroderma in North Macedonia.



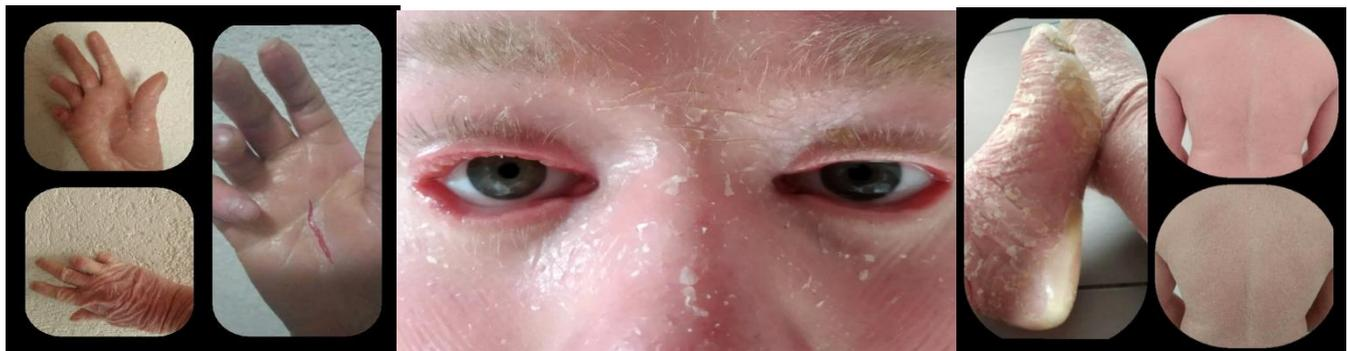

Figure 1: Clinical photos - Contractures on the fingers of patient's hands, Figure 2: Ectropion of the both eyes, Figure 3: Palmoplantarkeratoderma, contractures on the fingers of patient's legs on the left side of the picture.

The patient was using Topical emollients and topical keratolytic for dryness of skin. The patient had undergone a surgery to correct the contractions of his arms two years ago, which was unsuccessful. No oral manifestations were present in the case. An OPG was taken for routine dental examination. It revealed, endodontic treatment with teeth no 11, 12, 13, 14 and 23. Missing teeth with teeth no

CASE REPORT

A 29 year old male patient from Gostivar was born with low birth weight and low Apgar score (5/10). After birth, the skin was so cracked, that there were bleeding in certain places. Furthermore, the entire body, especially the head, was covered with yellow-green scales of varying size, which were firmly attached to the substrate. A biopsy from his skin was taken then and was sent to University of Zagreb for pathological analysis. Pathohistological finding of a part of the skin of the thigh showed hyperkeratosis with focal parakeratosis. Stratum granulosum was present in places. Also, there was moderate acanthosis with preserved architectonics of the epidermis. In the upper dermis, there was an inflammatory infiltrate. Many sections of the blood vessels, hair follicles, and sweat glands in the dermis were seen. There was no family history of similar or same illness.

On examination, the nails were very fragile and were growing in downward direction. Dryness of skin and pruritus were noted. 4th and 5th fingers of the right arm had reduced function, flexion contractions were also noted in these fingers. Ophthalmologic examination revealed ectropion on the eyes, congenital chronic dacryocystitis, and conjunctivitis. Depressive symptoms like grief and sleep disturbance sometimes arise, due to its condition.

22, 36, 38, 46, and 48. The teeth were extracted because of local pathology as sequelae to caries. The dental management was initiated with a preventive measure as the oral hygiene was compromised and patient was under high caries risk. Full mouth scaling and polishing was done followed by topical fluoride application. For the

management of his skin problem, he was referred to the Clinic of Dermatovenerology.

DISCUSSION

Non-bullous congenital ichthyosiform erythroderma (NBCIE) is characterized by grey-white scales on an erythematous background, induced by the accelerated mitotic rate of the epidermis and disruption of the epidermal barrier. Palmoplantar keratoderma, nail dystrophies, alopecia, ectropion and anhidrosis may accompany the disease. Lamellar ichthyosis is another form of autosomal recessive non-bullous ichthyosis which can be differentiated from NBCIE by the lack of erythroderma and the presence of characteristic large, dark-colored and plate-like scales. Recently, mutations in the genes ABCA12, TGM1, ALOXE3, ALOX12B, NIPAL4 and CYP4F22 have been determined in cases with NBCIE and/or lamellar ichthyosis. [4, 7-15]

New mutations associated with ichthyosis are presented in the literature [16,17]. Brown VL et al reported two NBCIE patients who have developed multiple aggressive nonmelanoma skin cancers, predominantly cutaneous squamous cell carcinoma. They claimed that NBCIE may be a risk factor for skin cancer development [18]. Mutation analysis in the study within 45 cases by Rajpopat Set al revealed that 52% of survivors had compound heterozygous mutations, whereas all deaths were associated with homozygous mutations. They concluded that compound heterozygotes appear to have a better survival advantage rate and with improved neonatal care and probably the early introduction of oral retinoids, the number of survivors is increasing [19].

Glaucoma in patients with nonbullous congenital ichthyosiform erythroderma (NBCIE) is a rare entity. Ichhpujani P et al present a case of NBCIE with glaucoma and dwarfism. They concluded that the nonbullous congenital ichthyosiform erythroderma (NBCIE), glaucoma, and dwarfism can often occur together and need to be assessed and managed individually. Early diagnosis of this spectrum is very helpful for improvement of patient management and also for improvement of patient's quality of life. Dermatologists must cooperate with ophthalmologists and must get an ocular examination conducted for ichthyosis patients [20]. There is limited information about the oral manifestations of this disorder. Oral and dental findings reported in ichthyosis patients have included gingivitis, periodontitis, enamel hypoplasia, high caries incidence, delayed primary and secondary eruption, bruxism, bifid teeth, the irregular morphology of teeth, alveolar ridging, fish mouth appearance, mouth breathing, xerostomia, and hyperkeratotic plaques on the tongue [1,3,21]. A case report by Choudhary R et al describes the dental management of a case of 5 years and

11-month-old child with NBCIE suffering from early childhood caries (ECC) under general anesthesia [22].

Generally, the diagnosis of ichthyosis, including all types and subtypes, is based on: clinical picture, positive family history, pathohistological findings, and an electron microscopic finding. In certain types, prenatal diagnosis with genetic testing is also possible. Doctors often use genetic testing in order to help them in treating and monitoring the patient. Another reason for the need for genetic testing is if a person who has ichthyosis or a family member plans to form a family. Hereditary ichthyoses are life-threatening illnesses, and therapy is symptomatic in order to alleviate the symptoms. The treatment is aimed at reducing hyperkeratosis by means of keratolytics and hydration of dry skin with emollients. Local treatment is carried out with the application of preparations containing urea 5-10% lotions or creams; salicylates 5-10% or combined with corticosteroids. Lacticum or lithic acid (citricum) 1-3% is used in creams; vitamin A-acid 0,05% (tretinoin). Corticosteroid creams are recommended for capturing the prevailing regions and erythrodermic forms. It is often necessary to swim in lukewarm water and skin care with neutral hydrating creams of vegetable origin and avoiding suppositories or pH 7.

In severe cases, systemic therapy with: corticosteroids at moderate doses of prednisolone is used temporarily. Oral retinoids (acitretinum-neotigason) can be used in severe forms of the disease, but are less tolerated than in the case of Lamellar Ichthyosis [23]. For some patients there is a marked improvement over time, but the disease often remains stable throughout life, with periods of exacerbation. The expected duration of life is normal. The disease has a strong impact on the quality of life due to altered physical appearance, troublesome symptoms and disease and therapy limitations. As a side effects of oral retinoid therapy, angular cheilitis and facial dermatitis may occur.

Patients with ichthyosis do not require any modification in their dental treatment most of the times. During dental treatment care must be taken to avoid manipulating the patient's skin, particularly in the perioral areas, since affected areas can be tender or friable. However, as a pediatric dentist one should be aware of the concurrent medical problem and its treatment, and also about possibility of hepatic toxicity with the use of retinoids, which can affect the choice of local anesthetic during dental treatment. Patient in our case report is a person with special needs and our country is making efforts to employ such persons. He has been employed by the Ministry of Health recently. Teamwork and more serious management and treatment are needed to resolve such severe cases of rare disease.

CONCLUSION

The prognosis of Erythrodermiaichthyosisformis congenital variable. The disease has a strong impact on the quality of life due to altered physical appearance, problematic symptoms and treatment restrictions.

REFERENCES

- Ramar K, Annamalai S, Hariharavel VP, et al. Oral manifestation of autosomal recessive congenital ichthyosis in a 2-year-old patient. *Case Rep Dent*. 2014;2014:483293.
- Nair KK, Kodhandram G S. Oral manifestations of lamellar ichthyosis: A rare case report. *Indian J Paediatr Dermatol* 2016;17:283-6
- Rathi NV, Rawlani SM, Hotwani KR. Oral manifestation of lamellar ichthyosis: A rare case report and review. *Journal of Pakistan Association of Dermatologists* 2013; 23(1): 99-102.
- Kelsell DP, Norgett EE, Unsworth H, et al. Harlequin Ichthyosis - A Case Report. *Ir Med J*. 2017 Aug 8;110(7):606.
- Haftak M, Cambazard F, Dhouailly D, et al. A longitudinal study of a harlequin infant presenting clinically as non-bullous congenital ichthyosisformerythroderma. *Br J Dermatol*. 1996 Sep;135(3):448-53.
- Young BD, Leigh IM, Eady RA, et al. Mutations in ABCA12 underlie the severe congenital skin disease harlequin ichthyosis. *Am J Hum Genet*. 2005 May;76(5):794-803.
- Scott CA, Rajpopat S, Di WL. Harlequin ichthyosis: ABCA12 mutations underlie defective lipid transport, reduced protease regulation and skin-barrier dysfunction. *Cell Tissue Res*. 2013 Feb;351(2):281-8.
- Aggarwal S, Kar A, et al. Novel ABCA12 mutations in harlequin ichthyosis: a journey from photo diagnosis to prenatal diagnosis. *Gene*. 2015 Feb 10;556(2):254-6.
- Akiyama M, Takizawa Y, Kokaji T, et al. Novel mutations of TGM1 in a child with congenital ichthyosisformerythroderma. *Br J Dermatol*. 2001 Feb;144(2):401-7.
- Wang T, Xu C, Zhou X, et al. Homozygous ALOXE3 Nonsense Variant Identified in a Patient with Non-Bullous Congenital Ichthyosisformerythroderma Complicated by Superimposed Bullous Majocchi's Granuloma: The Consequences of Skin Barrier Dysfunction. *Int J Mol Sci*. 2015 Sep 9;16(9):21791-801.
- Victor F, Schaffer JV. Lamellar ichthyosis. *Dermatol Online J*. 2005 Dec 30;11(4):13.
- Lin JC, Massera D, Ghalib M, et al. Hyperlipidemia secondary to acitretin therapy for lamellar ichthyosis associated with a NIPAL4 mutation improves on a plant-based diet and relapses on a standard Western diet. *Clin Nutr ESPEN*. 2018 Apr;24:54-57.
- Simpson JK, Martinez-Quiepo M, Onoufriadis A, et al. Genotype-phenotype correlation in a large English cohort of autosomal recessive ichthyosis. *Br J Dermatol*. 2019 Jun 6. doi: 10.1111/bjd.18211. [Epub ahead of print]
- Hotz A, Bourrat E, Küsel J, et al. Mutation update for CYP4F22 variants associated with autosomal recessive congenital ichthyosis. *Hum Mutat*. 2018;39(10):1305-13.
- Pohler E, Cunningham F, Sandilands A, et al. Novel autosomal dominant mutation in loricrin presenting as prominent ichthyosis. *Br J Dermatol*. 2015 Nov; 173(5): 1291–1294.
- Hatsell SJ, Eady RA, Wennerstrand L, et al. Novel splice site mutation in keratin 1 underlies mild epidermolytic palmoplantar keratoderma in three kindreds. *J Invest Dermatol*. 2001 Apr;116(4):606-9.
- Brown VL, Farrant PB, Turner RJ, et al. Multiple aggressive squamous skin cancers in association with nonbullous congenital ichthyosisformerythroderma. *Br J Dermatol*. 2008 May;158(5):1125-8.
- Rajpopat S, Moss C, Mellerio J, et al. Harlequin ichthyosis: a review of clinical and molecular findings in 45 cases. *Arch Dermatol*. 2011 Jun;147(6):681-6.
- Ichhpujani P, Thakur S, Kumar S, et al. Juvenile Open Angle Glaucoma With Nonbullous Congenital Ichthyosisformerythroderma. *J Glaucoma*. 2018 Nov;27(11):e180-e182.
- Ahn H, Yoon RK. Netherton syndrome: dental considerations. *J Clin Pediatr Dent*. 2009 Fall;34(1):77-9.
- Choudhary R, Satish V. Dental Treatment of a Child Suffering from Non-bullous Congenital Ichthyosisformerythroderma under General Anesthesia. *Int J Clin Pediatr Dent*. 2015 May-Aug;8(2):157-62.
- Damodaran K, Bhutada A, Rastogi S. A Unique Preparation and Delivery Method for Acitretin for Neonatal Harlequin Ichthyosis. *J Pediatr Pharmacol Ther*. 2018 Mar-Apr;23(2):164-167.

Acknowledgement:

The authors express gratitude towards patient and his family's cooperation, and for giving consent to publish his photographs and results.

How to cite this article: Ambarkova V, Zisovska E, Kalcev G, et al. Erythrodermiaichthyosisformis congenital – a case report. *J Orofac Res*. 2019. Epub ahead of print.

Funding: None; Conflict of Interest: None Stated.